

CASE REPORT

Open Access

Infections following the application of leeches: two case reports and review of the literature

Benjamin Maetz^{1*}, Ralph Abbou¹, Jean Baptiste Andreoletti² and Catherine Bruant-Rodier¹

Abstract

Introduction: Since the 1980s, leeches have been ingeniously used in the management of venous flap congestion. The presence of anticoagulative substances in their saliva improves the blood drainage. Their digestive tract contains several bacterial species, the main ones being *Aeromonas hydrophila* and *Aeromonas veronii* biovar *sobria*, which contribute to the digestion of ingested blood. These bacteria can be the cause of infections.

Case presentation: We report two cases of septicemia related to *Aeromonas veronii* biovar *sobria* that presented after leeches had been applied to congested transverse rectus abdominis myocutaneous flaps for delayed mammary reconstructions.

Patient number 1 was a 55-year-old Caucasian woman who underwent a delayed breast reconstruction procedure. On the sixth postoperative day she showed a clinical presentation of septicemia. *Aeromonas veronii* biovar *sobria* was identified in the patient's skin and blood bacteriological samples. Her fever ceased after 4 days of antibiotic treatment.

Patient number 2 was a 56-year-old Caucasian woman who underwent a delayed breast reconstruction procedure. On the seventh postoperative day we noticed that she showed a clinical presentation of septicemia. *Aeromonas veronii* biovar *sobria* was identified in the patient's blood cultures and local bacteriological samples. An antibiogram showed resistance to amoxicillin/clavulanic acid. Her fever ceased on the eleventh postoperative day after 4 days of antibiotic treatment.

Conclusion: The rate of infection after application of leeches is not negligible. The concentration of *Aeromonas* inside the digestive tracts of leeches largely decreases when the patient is under antibiotic therapy. These germs are sensitive to third-generation cephalosporins and fluoroquinolones and resistant to amoxicillin/clavulanic acid. We recommend preventive treatment based on classical measures of asepsis and on oral antibioprophylaxis with a fluoroquinolone during the whole period of treatment by leeches.

Keywords: *Aeromonas veronii* biovar *sobria*, Infection, Leeches, TRAM flap, Venous congestion

Introduction

Leeches have been used for therapeutic purposes since 3500 B.C. Their qualities were discovered in former Egypt, China and India. A mural painting representing a nurse applying a leech to a patient's forehead was discovered in a grave in Thebes (origin of the pharaohs of the 18th dynasty). The first written reference goes back to the second century B.C. and deals with the treatment of poisonous bites. The use of leeches reached a peak in the nineteenth century for various indications: laryngitis,

ophthalmic problems, cerebral apoplexy, obesity, and mental disorders. In 1884, Haycraft discovered hirudin which is the main anticoagulative substance in leeches' saliva [1]. In 1955, Markwardt was the first to isolate hirudin from the pharyngeal glands of leeches. Nowadays, this substance is only produced by genetic engineering. It was in 1981 that Foucher described for the first time the use of leeches in the treatment of venous congestion during digital replantation [2]. Since then leeching has been used particularly for the treatment of venous drainage problems [3].

Leeches are divided hermaphrodite worms that feed on blood and they belong to the group of annelids. Many species are known and the two most commonly

* Correspondence: ben.maetz@wanadoo.fr

¹Department of Plastic and Maxillo-facial Surgery, Hôpitaux Universitaires de Strasbourg, 1, Place de l'Hôpital, Strasbourg Cedex 67091, France
Full list of author information is available at the end of the article

used in medical application are the *Hirudo medicinalis* and *Hirudo verbana* [4]. Their length is about 12cm and their weight is 2g to 5g. The mouth of the leech has three jaws; each jaw has approximately 100 tiny teeth. A leech also has a posterior suction device that it uses for stability. Medicinal leeches have two different mechanisms through which venous drainage can be achieved. The first mechanism is through the passive bleeding of the patient after each leech bite; this represents the majority of the average blood meal volume for a leech. They temporarily increase perfusion levels by actively drawing off blood and maintain physiologic requirements within the congested tissue. Laser Doppler flowmetry can demonstrate a significant increase in superficial skin perfusion around the leech bite [5,6]. Moreover, as the leech bite continues, it reduces congestion due to the anticoagulant effect of leech saliva, which contains thrombin inhibitor hirudin, apyrase, collagenase, hyaluronidase, factor Xa inhibitor and fibrinase I and II [2]. A leech consumes 5mL to 15mL of blood and induces oozing on the site of attachment of between 50mL and 100mL of blood during the 24-hour to 48-hour period after the leech is detached.

In clinical practice, the area that needs to be treated has to be cleaned with an antiseptic solution then with physiological serum because the leeches are very sensitive to odors [7]. During the process, leeches are handled with gloves. If the leech does not stick to the right place, then the leech has to be moved to the right area. When the leeches have ingested enough blood, they will fall away by themselves. Removing the leeches by hand can cause small phlegmons which are sources of infection. Leeches are applied once or twice a day until capillary circulation is restored (4 or 5 days; Figure 1).

In France, medicinal leeches are supplied by Ricarimpex®. Before being used, leeches are kept in a bowl of

sterile water under refrigeration. It is recommended to store leeches at a cool temperature ranging from 5°C to 7°C (42°F to 45°F) and no higher than 20°C (68°F). The water should be changed every week and a bacteriological sample taken once a month. Leeches' intestinal flora is composed of *Aeromonas hydrophila* and *Aeromonas veronii* biovar *sobria* [8] making the digestion of sampled red blood corpuscles easier. Since 1983, many infections due to these germs have been described after medical application [9].

We report two cases of septicemia related to *A. veronii* that presented after leeches had been applied to congested transverse rectus abdominis myocutaneous (TRAM) flaps for delayed mammary reconstructions before reviewing the international literature on the topic.

Case presentation

Patient number 1

The first patient was a 55-year-old Caucasian woman who underwent a mastectomy for a breast cancer followed by radiotherapy and chemotherapy. Three years after those treatments, she underwent a delayed breast reconstruction procedure with a pedicled TRAM flap.

Due to a massive and immediate venous congestion, she had to undergo 12 hours later a second operation and the flap had to be moved back to the initial position. Due to persistent venous congestion, a treatment with leeches was started 2 days after this second operation. Neither an intraoperative nor a patient-related risk factor could explain the observed venous congestion.

On the sixth postoperative day, following 4 days of leeching, the vascular status of the flap improved, but the patient showed a clinical presentation of septicemia associated with 39.2°C hyperthermia, a white blood cell count of $27,44 \times 10^9/L$ and a C-reactive protein (CRP) level increased by 153mg/L.

While blood cultures and local bacteriological swabs were being analyzed, an intravenous antibiotic therapy was started including vancomycin (1.5g/day) and cefotaxime (6g/day) for 10 days, and amikacin (350mg/day) for 2 days.

A. veronii biovar *sobria* was identified in skin and blood bacteriological samples.

The fever ceased after 4 days of antibiotic treatment. After 10 days, oral clindamycin antibiotic therapy was prescribed for 10 days. The flap was moved back to the mammary position at day 12 after 48 hours of apyrexia. The patient left the hospital at day 19.

Patient number 2

The second patient was a 56-year-old Caucasian woman who underwent a mastectomy for a relapse after a first breast cancer treated by tumorectomy followed by radiotherapy. Despite the possibilities of immediate breast



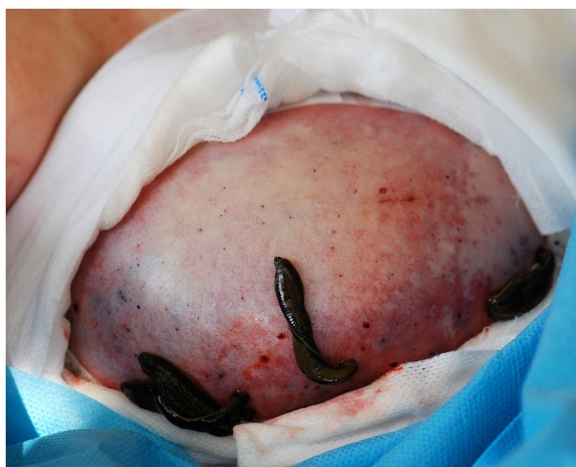

Figure 1 Venous congestion treated by leeches.

reconstruction, she refused to undergo such a procedure. Ten months later, she was motivated for a delayed procedure. Because we were not used to performing deep inferior epigastric perforator flaps at that time, she had a breast reconstruction using a pedicled TRAM flap.

Despite the absence of intraoperative complications and patient-related risk factors, the flap presented an early venous congestion that was treated from the second to the fifth postoperative day by leeching and heparin-moist gauzes. A partial necrosis settled in the mammary and abdominal area.

On the seventh postoperative day, we noticed a clinical presentation of septicemia associated with 39.8°C hyperthermia, a white blood cell count of $15 \times 10^9/L$ and a CRP level increased by 114mg/L.

On the eighth postoperative day, a necrotic area excision was practiced, associated with an intravenous probabilistic antibiotic therapy including amoxicillin/clavulanic acid (4g/day) and gentamicin (160mg/day) for 2 days.

A. veronii biovar *sobria* was identified in the patient's blood cultures and local bacteriological samples. An antibiogram showed resistance to amoxicillin/clavulanic acid, which was stopped at day 10 and replaced by cefotaxime (6g/day) for 10 days followed by oral ofloxacin (400mg/day) for eight days. The fever ceased on the eleventh postoperative day after four days of antibiotic treatment. She left the hospital at day 20.

For our two patients, the sample was plated to blood agar, Drigalski agar and a brain-heart infusion. The isolate was identified by using a Vitek 2 Gram-negative card (bioMérieux Inc., Marcy L'étoile, France). Antimicrobial susceptibility was tested by using a 24-hour disk-diffusion method on Mueller-Hinton agar plates incubated at 37°C in an ambient air incubator.

Discussion

Similar cases of infections due to leeching on TRAM flaps have been described in the literature [10]. It was in 1983 that Whitlock *et al.* suggested for the first time that there could be a risk of infection by *A. hydrophila* attached to leeching. Whitlock showed the presence of *A. hydrophila* on the leech's body by making bacteriological samples. These bacteria can be pathogenic for the human body especially when the flap has a bad vascularization [9]. In fact, each leech's bite potentially introduces the bacteria into tissue with poor microcirculation, setting the stage for a possible infection. In the literature, many cases of infection after leeching have been described [11]: 18 cases in 1992 by Lineaweaver [12], 19 cases in 1996 by De Chalain [13], 7 cases in 2002 by Sartor [14], and 47 cases in 2007 by Bauters [15]. The rate of infection can be important varying from 2.4% to 20.0% according to the literature: 17% in De Chalain [13] and 3% in Sartor's cases [14]. De Chalain *et al.* [13] described 19 cases of leech-related

Aeromonas infection. The flap salvage rate in infected patients dropped to 30% compared to an 83% flap survival rate in uninfected patients. The severity ranges from mild cellulitis and trivial episodes of wound drainage to more serious infections with abscess, tissue necrosis, septicemia and meningitis [16]. Several infections were observed at the donor site and at other sites far from the flap [12]. Unlike our two patients, in general, many patient-related risk factors were found that could explain the infection rate: immune deficiency, diabetes, hepatobiliary disease (cirrhosis), obesity, and tobacco use.

Infection starts most of the time during the first 10 days, but in some cases infection can appear a few weeks after leeching [16]. In our two cases, the delay between leeching and the beginning of septicemia ranges from 4 to 7 days. In Lineaweaver's [12] series of 18 patients infected after leeching, this delay ranges from 1 day to 10 days. In Sartor's series [14] of seven patients infected after leeching, this delay ranges from 2 days to 11 days.

Numerous germs have been identified from leeches [17]. The saliva from *H. medicinalis*, which is the most commonly used medicinal leech in Europe and Northern America, was put into culture by Mackay *et al.* and they showed the presence of *A. hydrophila* and *Aeromonas sobria* [18]. The most common germ is *A. hydrophila* but other pathogens that cause wound infections following leeching include *A. sobria* [19], and there are isolated reports of *Serratia marcescens* [20] and *Vibrio fluvialis* [21]. *A. veronii* biovar *sobria* was found in blood cultures as well as in local bacteriological samples of our two patients.

The *Aeromonas* produces a β -lactamase that induces a resistance to penicillin and first-generation cephalosporins [22]. This resistance is confirmed on the antibiogram of our two patients (Table 1). The antibiotic therapy using amoxicillin/clavulanic acid prescribed to the second patient was not efficient. Yet, as mentioned by Hermansdorfer [23], the third-generation cephalosporins, ciprofloxacin and aminosides are efficient on *Aeromonas*. Our two patients did not receive the same antibiotics because they were treated in two different hospitals of the same area. For the first patient the antibiotic therapy was quickly effective whereas for the second patient the antibiotic therapy became active only after associating cefotaxime to aminosides. The symptoms of our two patients disappeared after 4 days of antibiotherapy.

Before use and in order to avoid human infection, some authors propose immersing leeches in a solution of antibiotics for a few days or in a solution of chlorhexidine at 1:5000 before therapeutic use. Use of povidone iodine is excluded due to its absolute toxicity on leeches. Hokelek *et al.* consider that incubation of leeches with the appropriate antibiotics before application may contribute to prevent patients' infection [24]. Leeches' suction activity is preserved notwithstanding this treatment. Different

Table 1 Patients' antibiogram

Antibiotic	Patient 1	Patient 2
Amoxicillin	R	R
Amoxicillin/clavulanic acid	R	R
Piperacillin	S	S
Tazocillin	S	S
Cefalotin	R	S
Cefotetan	S	
Cefotaxime	S	S
Ceftazidim	S	S
Cefepim	S	
Imipenem	S	S
Aztreonam	S	S
Gentamicin	S	S
Tobramycin	S	S
Amikacin	S	S
Isepamicin	S	
Ofloxacin	S	S
Ciprofloxacin	S	S
Trimethoprim/Sulfamethoxazole	S	S

R: Resistant, S: Sensitive.

solutions of antibiotics were compared and analyzed; their efficiency and their impact on bacterial concentration inside the leeches' digestive tract was studied. The results showed that optimum eradication of bacteria from leeches was obtained with a dosage of 500µg per mL of ciprofloxacin and 1000µg per mL of ceftriaxone. Hokelek proposed the use of a solution of antibiotics with ciprofloxacin that was superior to ceftriaxone. Despite these preventive measures, some infectious cases were identified. In fact, no solution of antibiotics can totally eradicate the bacterial flora from the digestive tracts of leeches. Lineaweaver [25] nevertheless noticed an important decrease in the concentration of bacteria inside the digestive tracts of leeches when the patient is under an effective antibiotic therapy. Consequently, only the patients' antibioprophylaxis is able to reduce the risk of infection. In 2002, Chepeha *et al.* [26] used double coverage with ciprofloxacin and trimethoprim/sulfamethoxazole prophylaxis in eight patients treated for venous congestion with an average of 215 leeches per patient without any *Aeromonas* infection reported. In 2004, Whitaker *et al.* [27] proposed a prophylactic protocol for the patient based on an intravenous antibioprophylaxis associating a fluoroquinolone such as ciprofloxacin and an aminosid during the complete period of leeching. This treatment is followed by an oral one until complete healing is achieved. In 2007, Knobloch *et al.* [28] recommended a prophylactic antibiotic therapy with fluoroquinolone antibiotics such as 500mg of ciprofloxacin three times a day for 7 days. In the presence of

necrotic tissue or an open wound, oral antibiotic cover should be continued until wound closure. Effective antibiotic treatment may reduce the possibility of *Aeromonas* colonization of a devitalized portion of tissue and prevent late *A. hydrophila* infection [29].

Established infection is treated with antibiotics such as third-generation cephalosporins, along with aminoglycosides, fluoroquinolones, tetracycline, or trimethoprim/sulfamethoxazole [29].

As for our two patients, Hermansdorfer's and Braga's studies reveal that the *Aeromonas* is sensitive to fluoroquinolone, particularly ofloxacin and ciprofloxacin [23,30]. Ciprofloxacin is the most recommended prophylactic antibiotic for leech therapy because studies have consistently shown 100% sensitivity of *Aeromonas* strains isolated from medicinal leeches. So, an antibioprophylaxis with ofloxacin at 400mg/day or with ciprofloxacin 1g/day efficiently reduces the infection rate during the whole period of treatment. Tissue penetration is good and side effects are limited. Ofloxacin has an excellent oral bioavailability (close to 95%) and a lower cost considering the relatively few cases in which leeches are employed [31].

In 2011, Wang *et al.* described a ciprofloxacin and trimethoprim/sulfamethoxazole-resistant *Aeromonas* infection associated with leech therapy [32]. Studies that examined the antibiotic resistance profile of *Aeromonas* strains in industrial fish farms found a resistance to ciprofloxacin and to trimethoprim/sulfamethoxazole estimated to be 3% and 1%, respectively [33,34]. Currently, ciprofloxacin and trimethoprim/sulfamethoxazole resistances in *Aeromonas* are rare. In order to determine appropriate antibiotic prophylaxis on local resistance patterns, surgeons and infectious disease specialists have to collaborate. The increase in fluoroquinolone resistance needs to be cautiously monitored.

Conclusion

The rate of infection after leeching is not negligible. It varies from 2.4% to 20.0% according to the literature [11,12]. The concentration of *Aeromonas* inside the digestive tracts of leeches largely decreases when the patient is under antibiotic therapy. These germs are sensitive to third-generation cephalosporins and fluoroquinolones such as ofloxacin. We recommend preventive treatment based on classical measures of asepsis and on oral antibioprophylaxis with fluoroquinolones such as ofloxacin at 200mg twice a day during the whole period of treatment by leeches.

Consent

Written informed consent was obtained from the two patients for publication of these case reports and any accompanying images. A copy of the written consent is available for review by the Editor-in-Chief of this journal.

Competing interests

The authors declare that they have no competing interests.

Authors' contributions

BM and RA were involved in patients' management and wrote the manuscript. CBR also reviewed the literature. CBR operated on the first patient and JBA on the second one. All authors read and approved the final manuscript.

Author details

¹Department of Plastic and Maxillo-facial Surgery, Hôpitaux Universitaires de Strasbourg, 1, Place de l'Hôpital, Strasbourg Cedex 67091, France.

²Department of Plastic and Reconstructive Surgery, Hospital Emile Muller, 20, Rue Laennec, Mulhouse 68100, France.

Received: 13 March 2012 Accepted: 23 July 2012

Published: 25 October 2012

References

- Whitaker IS, Rao J, Izadi D, Butler PE: **Historical Article: *Hirudo medicinalis*: ancient origins of, and trends in the use of medicinal leeches throughout history.** *Br J Oral Maxillofac Surg* 2004, **42**(2):133–137.
- Foucher G, Henderson H, Maneaud M, Merle M, Braun FM: **Distal digital replantation: one of the best indications for microsurgery.** *Int J Microsurg* 1981, **36**:240–243.
- Batchelor AG, Davison P, Sully L: **The salvage of congested skin flaps by the application of leeches.** *Br J Plast Surg* 1984, **37**:358–360.
- Siddall ME, Trontelj P, Utevsy SY, Nkamany M, Macdonald KS: **Diverse molecular data demonstrate that commercially available medicinal leeches are not *Hirudo medicinalis*.** *Proc Biol Sci*. 2007, **274**(1617):1481–1487.
- Hayden RE, Phillips JG, McLear PW: **Leeches. Objective monitoring of altered perfusion in congested flaps.** *Arch Otolaryngol Head Neck Surg* 1988, **114**(12):1395–1399.
- Scnabl SM, Kuntz C, Unglaub F, Polykandriotis E, Horch RE, Dragu A: **Acute postoperative infection with *Aeromonas hydrophila* after using medical leeches for treatment of venous congestion.** *Arch Orthop Trauma Surg* 2010, **130**(10):1323–1328.
- Yantis MA, O'Toole KN, Ring P: **Leech therapy.** *Am J Nurs* 2009, **109**(4):36–42. quiz 43.
- Graf J: **Symbiosis of *Aeromonas veronii* biovar *sobria* and *Hirudo medicinalis*. The medicinal leech: a novel model for digestive tract associations.** *Infect Immun* 1999, **67**(1):1–7.
- Whitlock MR, O'Hare PM, Sanders R, Morrow NC: **The medicinal leech and its use in plastic surgery: a possible cause for infection.** *Br J Plast Surg* 1983, **36**(2):240–244.
- Bourdais L, Heusse JL, Aillet S, Schoentgen C, Watier E: **Leech-borne infection on a TRAM flap: a case report.** *Ann Chir Plast Esthet* 2010, **55**(1):71–73.
- Whitaker IS, Oboumarzouk O, Rozen WM, Naderi N, Balasubramanian SP, Azzopardi EA, Kon M: **The efficacy of medicinal leeches in plastic and reconstructive surgery: a systematic review of 277 reported clinical cases.** *Microsurgery* 2012, **32**(3):240–250.
- Lineaweaver WC, Hill MK, Buncke GM, Follansbee S, Buncke HJ, Wong RK, et al: ***Aeromonas hydrophila* infections following use of medicinal leeches in replantation and flap surgery.** *Ann Plast Surg* 1992, **29**(3):238–244.
- De Chalain TM: **Exploring the use of the medicinal leech: a clinical risk-benefit analysis.** *J Reconstr Microsurg* 1996, **12**(3):165–172.
- Sartor C, Limouzin-Perotti F, Legre R, Casanova D, Bongrand MC, Sambuc R, et al: **Nosocomial infections with *Aeromonas hydrophila* from leeches.** *Clin Infect Dis* 2002, **35**(1):E1–E5.
- Bauters TG, Buyle FM, Verschraegen G, Vermis K, Vogelaers D, Claeys G, et al: **Infection risk related to the use of medicinal leeches.** *Pharm World Sci* 2007, **29**(3):122–125.
- Ouderkirk JP, Bekhor D, Turett GS, Murali R: ***Aeromonas meningitis* complicating medicinal leech therapy.** *Clin Infect Dis* 2004, **38**(4):e36–e37.
- Whitaker IS, Kanya C, Azzopardi EA, Graf J, Kon M, Lineaweaver WC: **Preventing infective complications following leech therapy: is practice keeping pace with current research?** *Microsurgery* 2009, **29**(8):619–625.
- Mackay DR, Manders EK, Saggars GC, Banducci DR, Prinsloo J, Klugman K: ***Aeromonas* species isolated from medicinal leeches.** *Ann Plast Surg* 1999, **42**(3):275–279.
- Fenollar F, Fournier PE, Legre R: **Unusual case of *Aeromonas sobria* cellulitis associated with the use of leeches.** *Eur J Clin Microbiol Infect Dis* 1999, **18**(1):72–73.
- Pereira JA, Greig JR, Liddy H, Ion L, Moss AL: **Leech-borne *Serratia marcescens* infection following complex hand injury.** *Br J Plast Surg* 1998, **51**(8):640–641.
- Varghese MR, Farr RW, Wax MK, Chafin BJ, Owens RM: ***Vibrio fluvialis* wound infection associated with medicinal leech therapy.** *Clin Infect Dis* 1996, **22**(4):709–710.
- Haycox CL, Odland PB, Coltrera MD, Raugi GJ: **Indications and complications of medicinal leech therapy.** *J Am Acad Dermatol* 1995, **33**(6):1053–1055.
- Hermansdorfer J, Lineaweaver W, Follansbee S, Valauri FA, Buncke HJ: **Antibiotic sensitivities of *Aeromonas hydrophila* cultured from medicinal leeches.** *Br J Plast Surg* 1988, **41**(6):649–651.
- Hokelek M, Güneren E, Eroglu C: **An experimental study to sterilize medicinal leeches.** *Eur J Plast Surg* 2002, **25**:81–85.
- Lineaweaver WC, Furnas H, Follansbee S, Buncke GH, Whitney TM, Canales F, et al: **Postprandial *Aeromonas hydrophila* cultures and antibiotic levels of enteric aspirates from medicinal leeches applied to patients receiving antibiotics.** *Ann Plast Surg* 1992, **29**(3):245–249.
- Chepeha DB, Nussenbaum B, Bradford CR, Teknos TN: **Leech therapy for patients with surgically unsalvageable venous obstruction after revascularized free tissue transfer.** *Arch Otolaryngol Head Neck Surg* 2002, **128**(8):960–965.
- Whitaker IS, Izadi D, Oliver DW, Monteath G, Butler PE: ***Hirudo medicinalis* and the plastic surgeon.** *Br J Plast Surg* 2004, **57**(4):348–353.
- Knobloch K, Gohritz A, Busch K, Spies M, Vogt PM: ***Hirudo medicinalis* – leech applications in plastic and reconstructive microsurgery – a literature review.** *Handchir Mikrochir Plast Chir* 2007, **39**(2):103–107.
- Ardehali B, Hand K, Nduka C, Holmes A, Wood S: **Delayed leech-borne infection with *Aeromonas hydrophila* in escharotic flap wound.** *J Plast Reconstr Aesthet Surg* 2006, **59**:94–95.
- Braga A, Lineaweaver WC, Whitney TM, Follansbee S, Buncke HJ: **Sensitivities of *Aeromonas hydrophila* cultured from medicinal leeches to oral antibiotics.** *J Reconstr Microsurg* 1990, **6**(2):135–137.
- Wolfson JS, Hooper DC: **Fluoroquinolone antimicrobial agents.** *Clin Microbiol Rev* 1989, **2**:378–424.
- Wang EW, Warren DK, Ferris VM, Casabar E, Nussenbaum B: **Leech-transmitted ciprofloxacin-resistant *Aeromonas hydrophila*.** *Arch Otolaryngol Head Neck Surg* 2011, **137**(2):190–193.
- Akinbowale OL, Peng H, Grant P, Barton MD: **Antibiotic and heavy metal resistance in motile aeromonads and pseudomonads from rainbow trout (*Oncorhynchus mykiss*) farms in Australia.** *Int J Antimicrob Agents* 2007, **30**(2):177–182.
- Penders J, Stobberingh EE: **Antibiotic resistance of motile aeromonads in indoor catfish and eel farms in the southern part of the Netherlands.** *Int J Antimicrob Agents* 2008, **31**(3):261–265.

doi:10.1186/1752-1947-6-364

Cite this article as: Maetz et al: Infections following the application of leeches: two case reports and review of the literature. *Journal of Medical Case Reports* 2012 **6**:364.